# Necrobiosis Lipoidica Diabeticorum of the Scalp: A Case Report

#### Iraj Esfandiarpour, MD

Department of Drematology, Kerman University of Medical Sciences, Kerman, Iran

Corresponding Author: Iraj Esfandiarpour, MD Department of Drematology, Kerman University of Medical Sciences, Kerman, Iran

Email: irajesfandyar@yahoo. ca

Received: October 16, 2008 Accepted: November 24, 2008

#### Abstract

Necrobiosis lipoidica diabeticorum (NLD) is a rare chronic and granulomatous skin disorder that affects 0.3% of diabetic patients. Although the etiology and pathogenesis of NLD is still contraversial, it is thought that microangipathy has an important role. The legs are the most common site for NLD, but involvement of other areas such as the abdomen, upper extremities and scalp have been reported. We present a case of scalp and leg NLD which was diagnosed on the clinical and histopathological basis. (Iran J Dermatol 2009; 12: 93-95)

**Keywords:** necrobiosis lipoidica, necrobiosis lipoidica diabeticorum, diabetes mellitus

## Introduction

Necrobiosis lipoidica diabeticorum (NLD) is a rare, chronic and granulomatous disorder that affects 0.3% of diabetic patients <sup>1-4</sup>. Typical lesions of NLD occur as irregular, ovoid plaques with a violaceous, indurated periphery and a yellow centeral atrophic area. In the later stage of development, visible telangiectasia on the surface is common. The most commonly affected site is the leg. Eighty- five percent of cases involve the legs exclusively and only 2% have no leg involvement <sup>5</sup>.

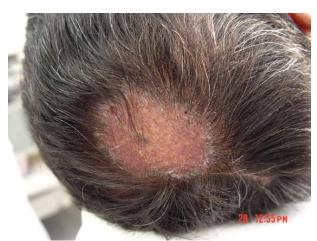

**Figure 1.** Yellowish coloured, annular plaque of cicatricial alopecia with scaly indurated margin associated with central atrophy and telangiectasia

The lesions of NLD may appear on other parts of the body including scalp <sup>6</sup>, face, abdomen and upper extremities <sup>3,7</sup>.

One-third of the lesions ulcerate, sometimes spontaneously or after trauma <sup>8</sup>. Hypohidrosis, partial alopecia and skin anesthesia within the lesions have been reported by others <sup>5</sup>. The clinical features on the scalp vary from large plaques of cicatricial alopecia to multiple small areas of scarring <sup>4</sup>. An atrophic form affecting predominantly the forehead and the scalp has been described <sup>6</sup>. In general, the differential diagnosis is

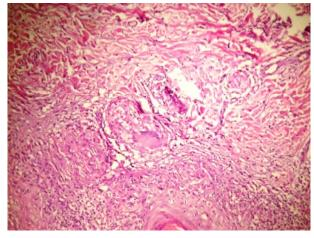

**Figure 2.** Degenerated collagen, surrounded by a palisade of histocytes, lymphocytes and fibroblasts, with many giant cells (H&E\*10).

sarcoidosis and granuloma annulare 6,9,10.

The pathogenesis of NLD is unknown. Among proposed causative factors. Microangiopathy and alteration of microcirculation have an important role in the pathogenesis <sup>4, 11</sup>. The majority of NLD patients are diabetics (both insulin and non-insulin dependent) but progression of the lesions dose not correlate with the control of the hyperglycemia <sup>11</sup>.

# Case Report

A 61-year-old man presented with approximately one year history of a painless, slowly enlarging annular hairless lesion on scalp. He had a history of diabetes mellitus and hypertension of 15 and 5 years ago, respectively. There was no personal or family history of any other diseases. Physical examination revealed a well - marginated 5X5 cm, yellowish coloured, annular plaque of cicatricial alopecia with scaly indurated margin associated with central atrophy and telangiectasia on the scalp (Figure 1). There was also a wellmarginated, 3X4 cm purple, hyperkeratotic and indurated plaque on the anterior part of right leg. lchtyotic dry skin and few shin spots were conspicuous on both legs. At the time of physical examination, patient was received glibenclamid 2.5 mg/daily, Atenolol 50 mg/daily and Amilodipine 5mg/daily. Systemic examination revealed no abnormality and blood counts, liver function tests, blood urea, creatinine, triglyceride (TG) and cholesterol were all normal. Blood glucose level was 122 mg/dl, and urine analysis showed one plus of alucose.

A 5-mm scalpel biopsy taken from the scalp lesion showed intact epidermis with some keratin plug in the epidermis layer, the dermis showed degenerated collagen, surrounded by a palisade of histocytes, lymphocytes and fibroblasts, with many giant cells. Mucin stain was negative (Figure 2).

A 4-mm biopsy taken from the right leg lesion showed multiple epithelioid cells granuloma with foreign body and langhans giant cells. Granulomas were bare or surrouded by lymphocytes. They were located mostly in the upper and mid dermis and occasionally in the deep dermis. Mucin stain was negative.

#### Discussion

NLD is a chronic granulomatous dermatitis that is usually associated with type-I diabetes mellitus (DM) and less frequently with type II <sup>12</sup>. The characteristic lesions occur on the pretibial skin and begin as a firm, dull-red papule or plaque which

slowly enlarges to become a yellowish, atrophic plaque with an erythematous edge. The surface is often glazed in appearance and telangiectatic vessels may be prominent. The lesions of NLD may appear elsewere on the body including the trunk, penis, upper extremities and scalp <sup>4,13</sup>.

Despite extensive investigations, the pathogenesis and cause of NLD is still unknown. Among the several theories, it is thought that microangiopathy has an important role 1,4,11. Diabetic microangiopathy, immune-complex vasculitis, and collagen abnormalities have been considered as possible underlying causes in recent publications 14.

Usually the entire thickness of the dermis or its lower third is affected by a process that exhibits a variable degree of granulomatous inflammation, obliterative endarteritis, degeneration of collagen (necrobiosis) and sclerosis.

The granulomatous component is usually conspicuous and there are histiocytes, a few scattered epithelioid histiocytes and giant cell (usually of langhans or foreign- body type). Older lesions, particularly in the middle and lower dermis often show thickening of their walls with proliferation of their endothelial cells. The process may lead to partial and rarely to complete occlusion of lumen 15,16.

Necrobiosis of the collagen is thought to develop as the aftermath of the resultant ischemia, which may also be expected to lead to epidermal ulceration and/or atrophy. The granulomatous reaction is believed to occur after the attempt by macrophages to remove the necrobiotic collagen. The differential diagnosis for NLD includes various granulomatous dermatitis. forms of The list granuloma comprises sarcoidosis, annulare, necrobiotic xanthogranuloma with paraproteinemia, annular elastolytic giant-cell granuloma and mycobacterial infections 16.

Scalp involvement by NLD is rare and has been reported in few cases <sup>17</sup>. We wanted hereby suggest that NLD should be considered in any patient presenting with hairless granulomatous lesions on the scalp and granulomatous lesion on the lea.

### References

- Jennifer LB, John EO. Skin manifestation of alterations and disorders of the endocrine system (Diabetes mellitus). In: Fitzpatrick TB, Eisen AZ, wolf K, freedberg IM, Austin KF (Eds). Dermatology in General Medicine. New York, McGraw- Hill 2004: 1651-61.
- Jabbour SA, Miller JL. Endocrinopathies and the skin. Int J Dermatol 2000;39:88-9.

- Metz G, Metz J. Extracrural manifestation of necrobiosis lipoidica. Isolated involvement of the head. Hautarzt 1997;28:359-63.
- 4. Ozcanli C, Yildirim M, Baysal V, Karahan N. A case of multiple necrobiosis lipoidica Diabeticorum: a good response to acetylsalicylic acid Treatment. Suieyman Demirel universities tip fakultesi Dergisi 2001; 8:12-15.
- Lowith MH, Dover JS. Necrobiosis lipoidica. J Am Acad Dermatol 1991;25:735-48.
- Sinclar RD. Acquired cicatricial alopecia: Necrobiosis lipoidica, granuloma annulare and sarcoidosis. In: Burns T, Breathnach S, Cox N, Griffiths Ch (Eds). Rook's Textbook of Dermatology. 7th ed. UK, Blackwell publishing company 2004; 63. 46-61.
- Savin JA. Diabetes mellitus, sarcoidosis or necrobiosis lipoidica? Proc Roy Soc Med 1969; 62:350.
- 8. Jelinek JE. Cutaneous manifestations of diabetes mellitus. Int J Dermatol 1994:33:605-16.
- Katta R, Nelson B, Chen D, Roenigk H. Sarcoidosis of the scalp: a case series and review of the literature. J Am Acad Dermatol 2000;42:690-2.
- Wong GA, Verbov JL. Subcutaneous granuloma annulare of the scalp in a diabetic child. Pediatr Dermatol 2002;19:276-7.

- Nguyen K, Washenik K, Shupack J. Necrobiosis lipodica diabeticorom treated with chloroquine. J Am Acad Dermatol 2002;46:34-6.
- 12. Wee SA, Possick P. Necrobiosis lipoidica. Dermatol Online J 2008;10:18.
- Imakado S, Satomi H, Ishikawa M, et al. Diffuse necrobiosis lipodica diabeticorum associated with non- insulin dependent diabetes mellitus. Clin Exp Dermatol 1998;23:271-3.
- 14. Sizmaz S, Pelit A, Bolat F, Tuncer I, Akova YA. Periorbital necrobiosis lipoidica diabeticorum: case report. Int Ophthalmol 2008;28:307-9.
- Helander I, Niemi KM, Tyrkko J. Atypical necrobiosis lipoidica of the face. Acta Derm venereol 1978;58 :276-7.
- Shapiro PE. Noninfectious Granulomas. In: Glusac EJ, Shapiro PE (Eds). Lever's histopathology of the skin. 9th ed. Lippincott Williams and Wilkins 2005; 377-8.
- Heng MC, Song MK, Heng MK. Healing of necrobiotic ulcers with antiplatelet therapy. Correlation with plasma thromboxane levels. Int J Dermatol 1989;29:195-7.